PALLE GOPALREDDY 18/11/2022 15:46:18

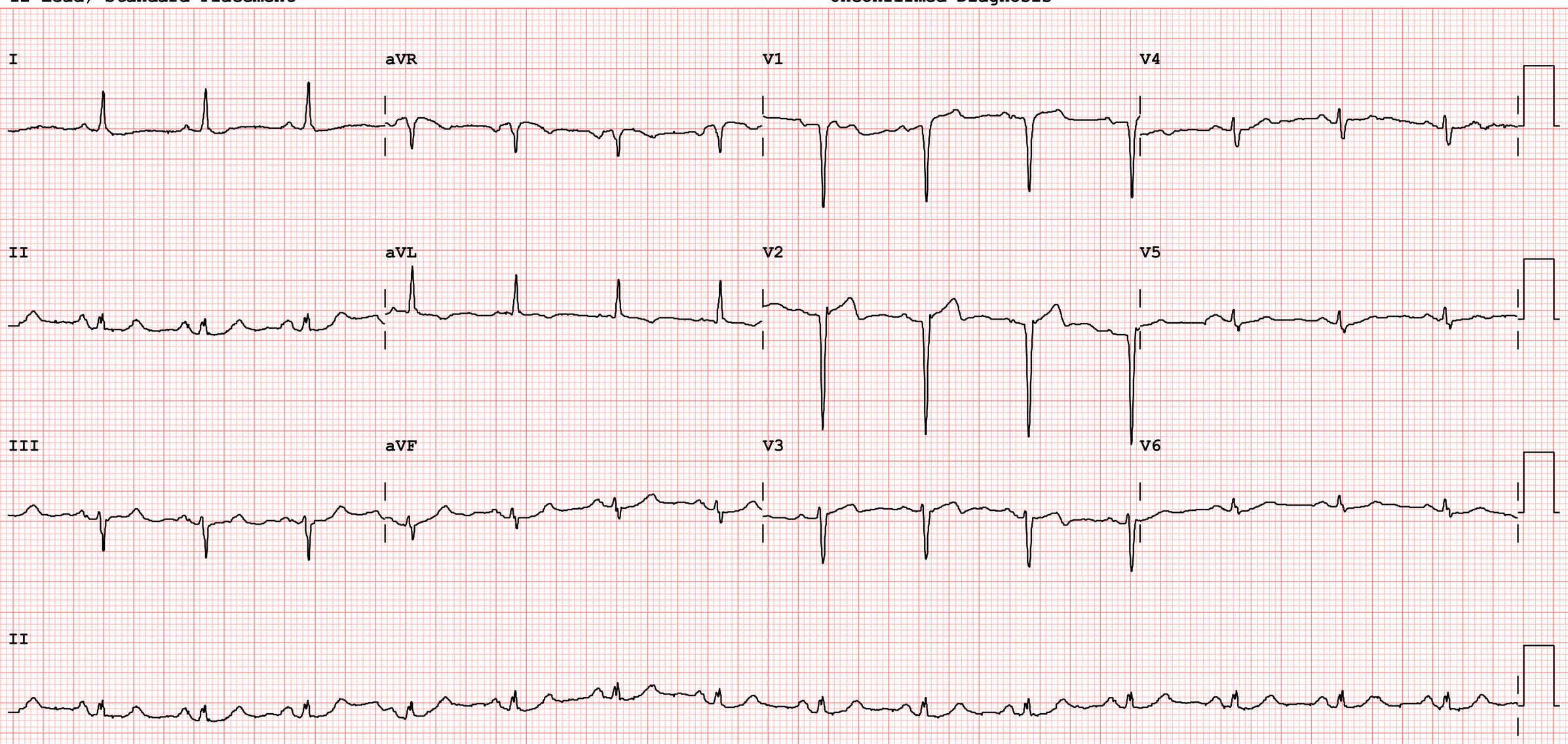
59 Years Male SRINIVASA HEART CENTRE,HNK,WGL.

Rate	87
RR	690
PR	156
QRSD	82
QT	320
QTcB	385
QTcF	362
--AXIS--	
P	54
QRS	-2
T	84

. SINUS RHYTHM.....normal P axis, V-rate 50- 99
. ANTEROSEPTAL INFARCT, OLD.....Q >40mS, V1-V2
. BASELINE WANDER IN LEAD(S) V2

- ABNORMAL ECG -

12 Lead; Standard Placement Unconfirmed Diagnosis



Device: Speed: 25 mm/sec Limb: 10 mm/mV Chest: 10.0 mm/mV F 60~ 0.15-150 Hz 100B CL P?